

Fig.1A

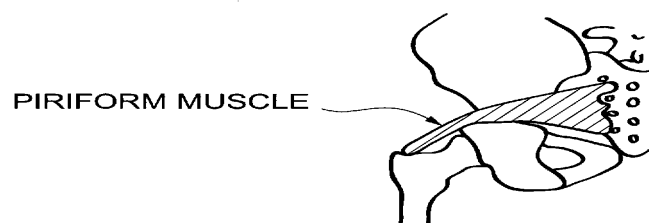

Fig.1B

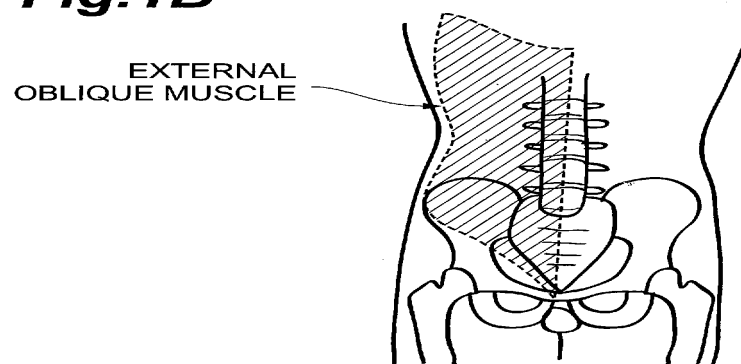

Fig.2A



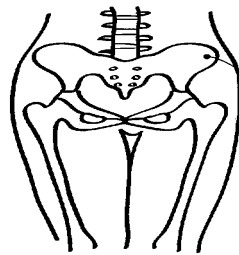

ILIUM

Fig.2B



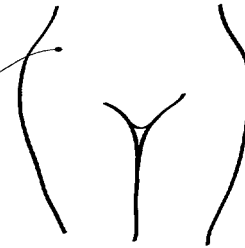

ILIUM

Fig.2C



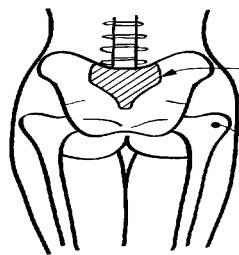

SACRUM

GREATER
TROCHANTER

Fig.2D



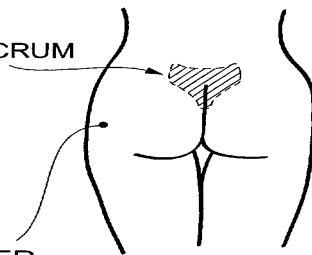

SACRUM

GREATER
TROCHANTER

Fig.3A

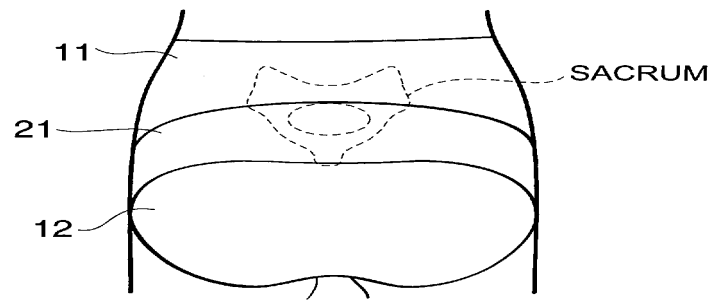

Fig.3B

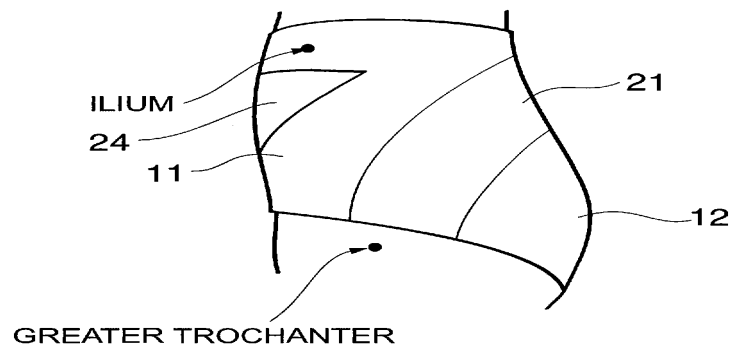

Fig.4

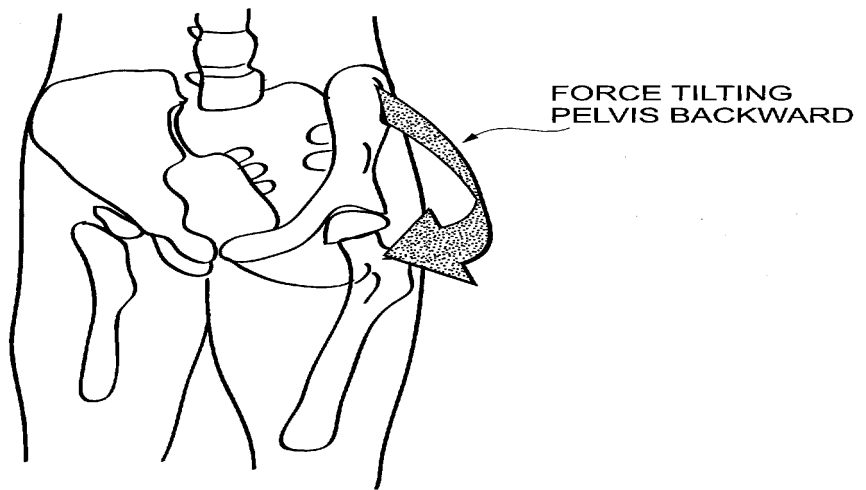

Fig.5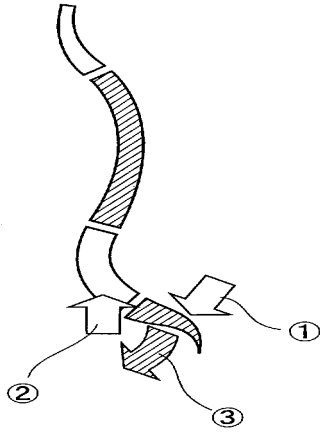 **Fig.6**

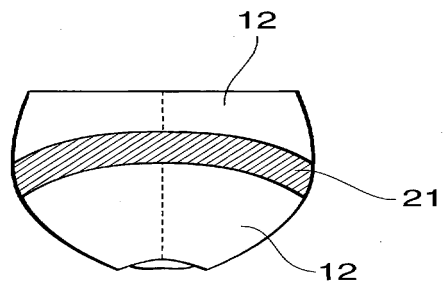

6/13

Fig.7A

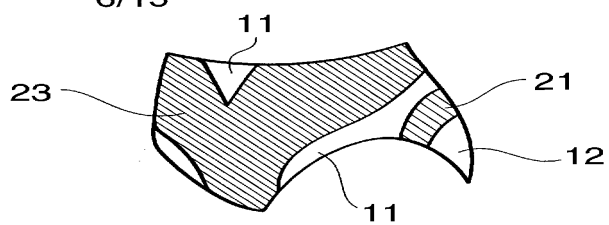

Fig.7B

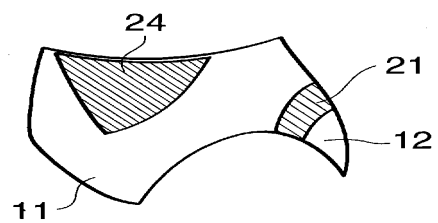

Fig.7C

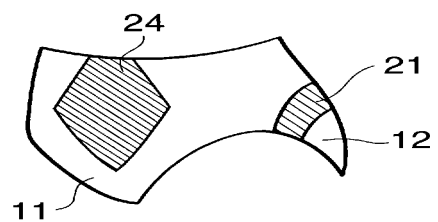

Fig.7D

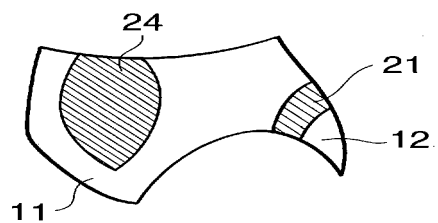

Fig.7E

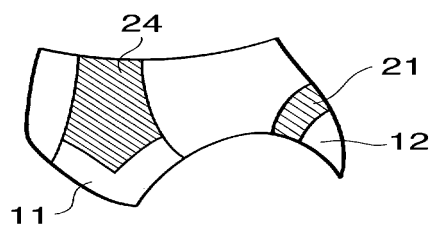

Fig.8

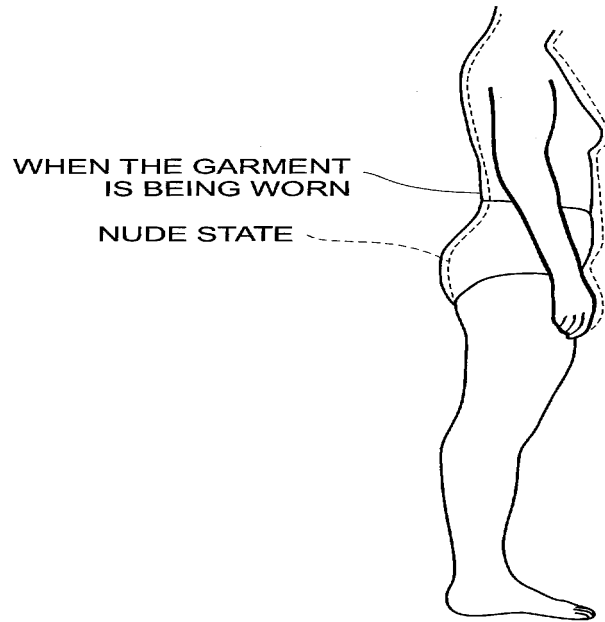

Fig.9A

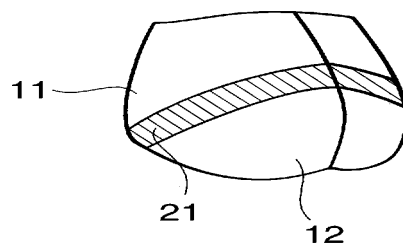

Fig.9B

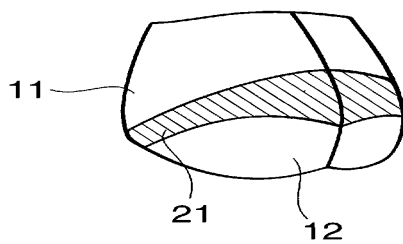

Fig.10A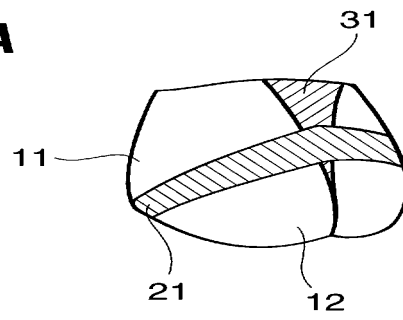 **Fig.10B**

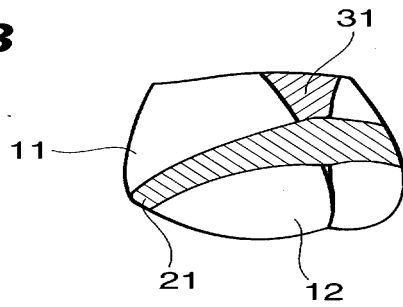

Fig. 11A

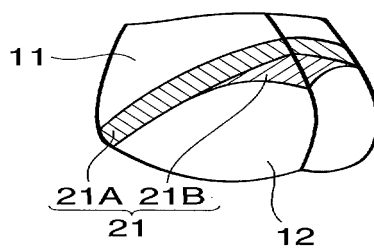

Fig. 11B

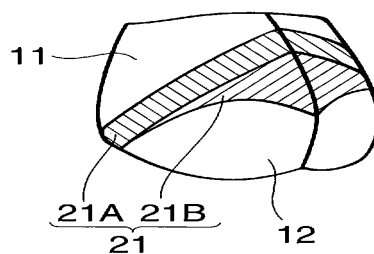

Fig. 11C

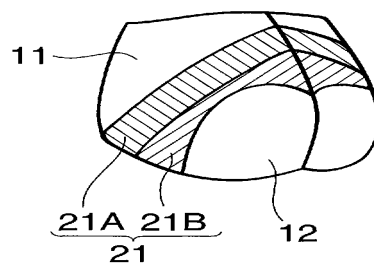

Fig.12

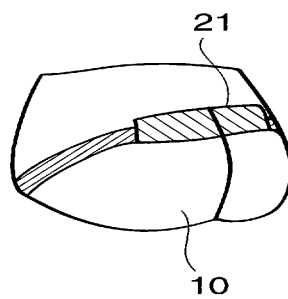

Fig.13

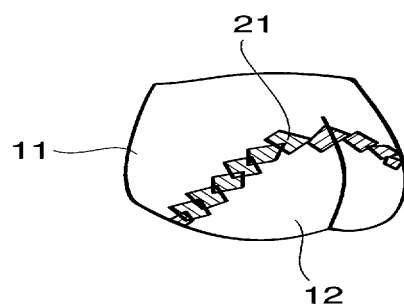

Fig.14A

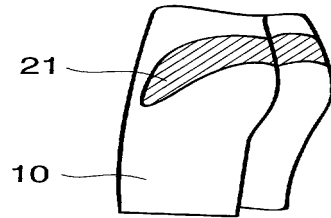

Fig.14B

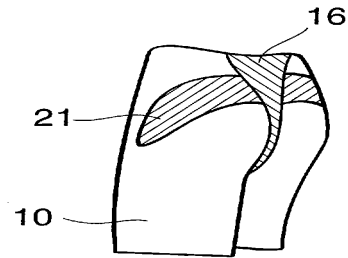

Fig.14C

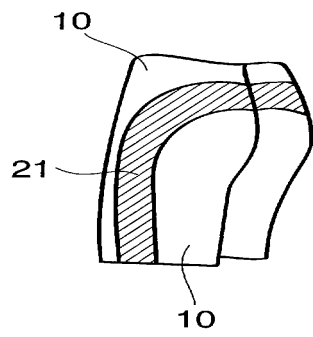

Fig.14D

